



PRESENTING CLINICAL SIGNS

DATE History: Possible gallop sound. Pre-anesthetic evaluation (neuter, dental)

ECHOCARDIOGRAPHIC FINDINGS

2D, M-mode, and Doppler study.

PERFORMED BY:

Left atrial size is normal. The mitral valve appears normal. Left ventricular wall thickness is normal. Left ventricular internal dimensions are normal. Left ventricular systolic function is normal. The aorta and aortic valve appear normal. Right atrial and right ventricular dimensions are normal. The tricuspid appears normal. The pulmonary artery and pulmonic are normal. No shunting lesions are visualized. No pericardial effusion or cardiac masses are seen.

Dr. Meredith Swart

INTERPRETED BY

Keith Blass, DVM,
MS, DACVIM
(Cardiology)

IVSd - 4.4 mm
LVPWd - 4.3 mm
LVIDd - 16.5 mm
LVIDs - 8.6 mm
FS - 47.9%
LVOT - 0.86 m/s
RVOT - 1.01 m/s

PATIENT

Nudacris Chewning

ASSESSMENT/RECOMMENDATIONS

Normal echocardiogram

SPECIES

This examination demonstrates no evidence of structural heart disease. As such, no reason for Nudacris's possible gallop sound is appreciated in the image set.

Feline

No therapy is recommended based on this exam, and there are no contraindications to general anesthesia or the use of any anesthetic agents.

BREED

Sphinx

A recheck echocardiogram is recommended if new physical exam and/or clinical abnormalities suggestive of the presence of cardiac dysfunction develop.

SEX

MI

AGE

5 y

WEIGHT

6.9 lb



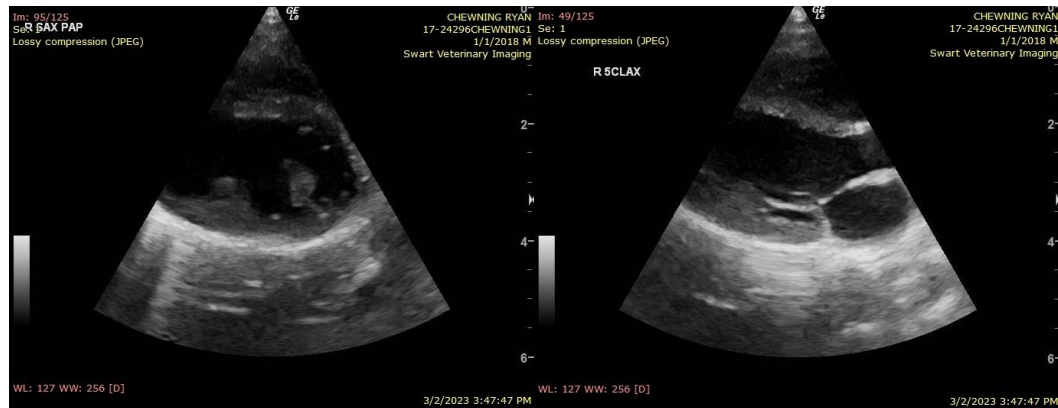

HOSPITAL NAME

Swart Veterinary
Imaging

The information and recommendations provided are based on the images presented by the referring veterinarian. No evaluation can be communicated regarding pathology that was not visible in the image/video clips provided.

REFERRING VET

Dr. Swart

Thank you for this referral. If the clinical or image interpretation does not parallel your findings or if I can be of any further assistance please contact me.



DATE

3/7/23

Keith Blass, DVM, MS, DACVIM (Cardiology)
KeithBlass@gmail.com
631-804-5754

PERFORMED BY:

Dr. Meredith Swart

INTERPRETED BY

Keith Blass, DVM,
MS, DACVIM
(Cardiology)

PATIENT

Nudacris Chewning

SPECIES

Feline

BREED

Sphinx

SEX

MI

AGE

5 y

WEIGHT

6.9 lb

HOSPITAL NAME

Swart Veterinary
Imaging

REFERRING VET

Dr. Swart